# **Journal of Medical and Health Studies**

ISSN: 2710-1452 DOI: 10.32996/jmhs

Journal Homepage: www.al-kindipublisher.com/index.php/jmhs



# | RESEARCH ARTICLE

# Extra Luminal Migration of Fishbone to the Spleen: A Complication of Foreign Body Ingestion

Dr. Ameera Ali Abdulaziz Khalafallah, Chief Resident, General Surgery Department, Salmaniya Medical Complex, Kingdom of Bahrain.

- Dr. Zainab Mohamed Mahdi, Emergency Medicine Resident, Salmaniya Medical Complex, Kingdom of Bahrain.
- Dr. Fatema Mohsen Al-Asfoor, Emergency Medicine Resident, Salmaniya Medical Complex, Kingdom of Bahrain.
- Dr. Zainab A. Marathi, Clinical Attachment, Salmaniya Medical Complex, Kingdom of Bahrain.
- Dr. Ali Haider Ali, Emergency Medicine Resident, Salmaniya Medical Complex, Kingdom of Bahrain.
- Dr. Rugaya Al Shamma, Emergency Medicine Resident, Salmaniya Medical Complex, Kingdom of Bahrain.
- Dr. Eman Saleh Al Mulla, Emergency Medicine Resident, Salmaniya Medical Complex, Kingdom of Bahrain.
- Dr. Sara Abdulaziz Ahmed, Emergency Medicine Resident, Salmaniya Medical Complex, Kingdom of Bahrain.
- Dr. Ali Ahmed Abdulaziz Omran Hasan, Emergency Medicine Resident, Salmaniya Medical Complex, Kingdom of Bahrain.

Corresponding Author: Dr. Ali Haider Ali, E-mail: Alihaiderali97@outlook.com

## ABSTRACT

The ingestion of foreign bodies, either accidentally or intentionally, is a common complaint in the emergency department. Most patients may present with symptoms of upper airway obstruction if ingested into the trachea, while others may present with abdominal pain due to a gastrointestinal obstruction. Although relatively uncommon, some patients may be completely asymptomatic and complain of complications of ingestion. In rare instances, the foreign body may migrate and get encapsulated within other organs such as the spleen, lung, and liver. This case follows a 74-year-old male complaining of abdominal pain with a computed tomography (CT) finding showing encapsulated fish bone within the spleen.

### **KEYWORDS**

Fishbone; spleen; foreign bodies; perforation

# | ARTICLE INFORMATION

**ACCEPTED:** 01 January 2025 **PUBLISHED:** 02 February 2025 **DOI:** 10.32996/jmhs.2025.6.1.12

#### 1. Introduction

Ingestion of foreign bodies is an extremely common complaint within the emergency department. It is more common in extreme ages, patients with psychiatric illnesses, and alcoholics (1). Fish bones are small pointed foreign bodies that are frequently ingested accidentally. Although in most cases they pass spontaneously, they could lead to possible dangerous complications through their passage in the digestive tract. In rare cases, sharp foreign bodies migrate extraluminally into adjacent organs. Diagnosing these complications could be challenging when a patient presents with atypical symptoms. Computed tomography (CT) with contrast can assist in diagnosing the exact location of migrated foreign bodies (2). Gastrointestinal perforation of foreign bodies like fishbone can either present as acute abdominal pain or later as an intraabdominal collection (3). Management of foreign body ingestion is mostly conservative, although some may need endoscopic removal (4). Surgery is rarely required (4).

Copyright: © 2025 the Author(s). This article is an open access article distributed under the terms and conditions of the Creative Commons Attribution (CC-BY) 4.0 license (https://creativecommons.org/licenses/by/4.0/). Published by Al-Kindi Centre for Research and Development, London, United Kingdom.

#### 2. Case Presentation

A 74-year-old Middle Eastern Male patient, presented to the emergency department with a complaint of sudden onset left lower abdominal pain for one-day duration. The patient had a history of chronic constipation. There was no history of nausea, vomiting, or urinary symptoms. On examinations, the patient was in mild pain with a heart rate of 95 beats per minute and a blood pressure of 138\73 mmHg. Per abdomen examination suprapubic and left lower quadrant tenderness. Laboratory investigations showed a hemoglobin of 12.2 g\dL and, a white blood cell count of 5.8. The liver function test and kidney function test were within normal limits.

An urgent contrast-enhanced computed tomography (CT) scan was done and relieved a linear hyperdense structure within the lateral aspect of the spleen, with the small splenic hypodense subcapsular region (figure One). When the patient was asked specifically about fish ingestion, he mentioned that he ate fish three days before the presentation to the emergency department.

The patient was admitted under the care of the general surgery team for observation and conservative management. He had uneventful hospitalization and was discharged after four days in stable condition.

Figure One: Computed Tomography (CT) Findings.

#### Discussion

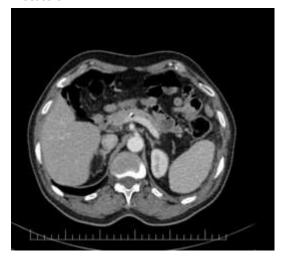

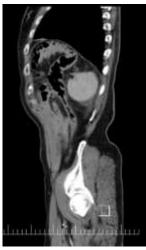

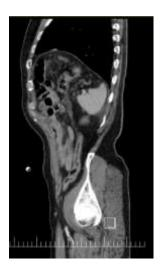

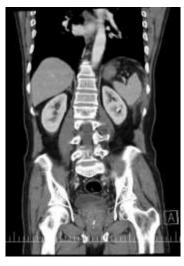

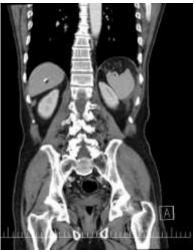

The spleen is a unique organ that can be divided into the white pulp, which consists of aggregates of lymphoid-rich regions containing discrete areas for B cells & Della & De

layers of the skin and gut, makes foreign bodies being found in it plausible.

The most common organs affected by the migrating of penetrated objects are the skin & amp; the gastrointestinal tract (5). Foreign bodies can through many ways, including ingestion, aspiration, or direct penetration. These injuries have shown to be more prevalent in the first decade of life with male predominance, ingestion injury is usually seen with abdominal FB, which can also migrate to extraluminal, solid organ migration. Feng et al. have described in a literature review 11 FB cases in the liver (2 were transcutaneous migration and 11 were extraluminal migration). FB migration to the spleen was similarly reported. The majority of the patients had no distinct memory of possible routes of migration (9). In our case, we assume extraluminal migration based on the history and the fact that the foreign body is a fishbone.

This unique condition comes with a variety of presentations, ranging from incidental findings in asymptomatic patients to splenic rupture and other complications (10). Malice Sierra-Riuz et al, have reported an unusual case of splenic rupture as a result of extra luminal migration of an ingested fish bone to the spleen, similar cases were reported with sewing needles by Cemil et al, Dr. CK Jakhmola, and Simbarashe et al. (1,2,3,). Gizem in-Aslan et al. described a surprising case of a six-month-old male patient admitted to the hospital due to constipation. His physical examination was unremarkable. However, his abdominal X-ray revealed a FB located in the Left upper quadrant, which was confirmed by Computerized Tomography (CT) was located in the splenic parenchyma, an exploratory laparotomy was then done, which revealed a 21G syringe needle that had been broken for sampling. It was located superficially on the lateral part of the spleen. It was simply removed by forceps with no post-operative complications (9).

Fish bone migration from the gastrointestinal tract is highly unfamiliar, to the best of our knowledge, this is the second case reported of a fish bone in the English medical literature.

Foreign bodies impacted in the skin or soft tissue appendages may be left alone. However, The nature & Decision of the foreign body highly impact the clinical approach to the patient, as sharp objects, especially in hallow, visceral organs can cause erosion, ulceration, or perforation, which can lead to devastating complications such as intussusception, liver abscess, fistulas, and even appendicitis. (7).

With the advancement of laparoscopic techniques, the safe extraction of impacted foreign bodies and the estimation of the extent of the damage has become achievable, in opposition to the prior techniques of laparotomy and exploration which required large incisions, long durations, and increased morbidity (7). The approach to splenic foreign bodies depends on multiple factors, including the patient's age, symptoms, type of the foreign body, and the risk of developing any complications. As for the operative approach, three options should be considered, a total splenectomy, partial splenectomy, or solely removing the foreign body. The patient should be informed and prepared for transfusion of blood in the event of bleeding after removing the foreign body. Gizem also mentioned the importance of considering Munchausen Syndrome by Proxy (MSBP) and child maltreatment when dealing with the pediatric age group, as children should be protected and kept away from sharp objects at all times (9).

#### 4. Conclusion

Foreign body ingestion is a common issue encountered in accident and emergency departments. This case presents an elderly patient with a foreign body located in the spleen, a rare finding with only a few cases documented in the literature. The patient's history revealed an extraluminal migration of the foreign body, while other reported cases typically involve penetrating cutaneous injuries with sharp objects that penetrate the spleen. A CT scan is the most reliable diagnostic tool for such cases. Treatment approaches vary depending on the patient's overall condition and the extent of splenic injury. In our case, the patient was managed conservatively.

Funding: This research received no external funding.

**Conflicts of Interest:** The authors declare no conflict of interest.

**Publisher's Note**: All claims expressed in this article are solely those of the authors and do not necessarily represent those of their affiliated organizations, or those of the publisher, the editors and the reviewers.

#### **References:**

- [1] Gheorghiu MI, Bolliet M, David P, Denis B. Case report of abdominal left upper quadrant collection secondary to fish bone perforation. Med Pharm Rep. 2020;93(3):301-305. doi:10.15386/mpr-1429
- [2] Abraham, Sania M., Janhvi J. Bhate, and Bini Faizal. "Extraluminal migration of a foreign body: A bolt from the blue." Amrita Journal of Medicine 19.3 (2023): 136-139. (10.4103/AMJM\_8 23)
- [3] Hakeem, A., et al. "Delay in diagnosis and lessons learned from a case of abdominal wall abscess caused by fishbone perforation." The Annals of The Royal College of Surgeons of England 97.3 (2015): e39-e42. https://doi.org/10.1308/003588414X14055925060154

- [4] Velitchkov NG, Grigorov GI, Losanoff JE, Kjossev KT. Ingested foreign bodies of the gastrointestinal tract: retrospective analysis of 542 cases. World J Surg. 1996 Oct;20(8):1001-5. doi: 10.1007/s002689900152. PMID: 8798356.
- [5] Dr. CK Jakhmola, An Unusual Foreign Body (Sewing Needle) In the Spleen, http://dx. Doi. org/10.17659/01.2014.0034
- [6] CemilA. Isbir, Cevdet Duger, Sinan Gursoy, Kenan Kaygusuz, Iclal Ozdemir Kol, Ahmet Bozdag, Caner Mimaroglu, Puzzling and Rare Cause of Chest and Shoulder Pain: Migrated Forgien Body to the Spleen, https://doi.org/10.1111/j.1526-4637.2012.01520.x,
- [7] Simbarashe Gift Mungazi, Wedu Ndebele, Taurai Zimunhu, Munyaradzi Magara, Bothwell Mbuwayesango, David Muchuweti, Edwin G. Muguti, Grace Gwini, Danboy Gandanhamo, Foreign body of the spleen from percutaneous entry, https://doi.org/10.1016/j.epsc.2019.02.016
- [8] Structure and function of the spleen, https://doi.org/10.1038/nri1669
- [9] Foreign Body Punctured the Spleen: An incidental diagnosis, 10.24953/turkjped.2017.01.019
- [10] An unusual penetrating injury in an infant: straight-pin migration from the back to the stomach, https://doi.org/10.1016/j.jpedsurg.2006.03.039q